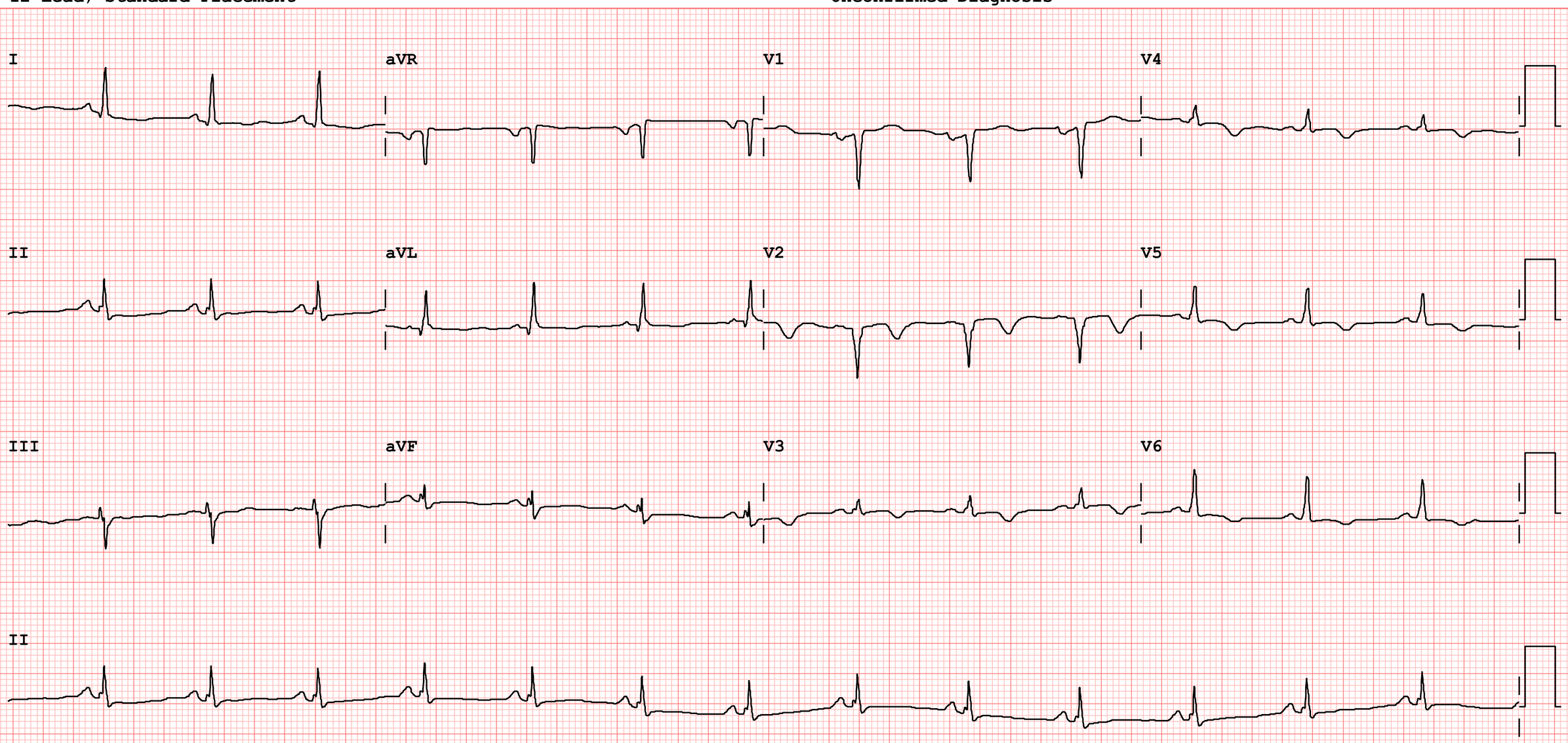
ARURI PRABHAKAR 30/05/2024 11:51:41

53 Years Male SRINIVASA HEART CENTRE,HNK,WGL.

Rate	83	. SINUS RHYTHM.....normal P axis, V-rate 50- 99
RR	723	. PROBABLE LEFT ATRIAL ENLARGEMENT.....P >50mS, <-0.10mV V1
PR	135	. ANTEROSEPTAL INFARCT, AGE INDETERMINATE.....Q >35mS, T neg, V1-V2
QRSD	104	. BASELINE WANDER IN LEAD(S) II,V2,V3,V4,V5,V6
QT	412	
QTcB	485	
QTcF	459	
--AXIS--		
P	50	
QRS	-1	
T	160	

- ABNORMAL ECG -

12 Lead; Standard Placement Unconfirmed Diagnosis



Device: Speed: 25 mm/sec Limb: 10 mm/mV Chest: 10.0 mm/mV F 60~ 0.15-150 Hz 100B CL P?